Total Sialic Acid, Oxidative Stress and Histopathological Changes in Rainbow Trout Saprolegniasis (Oncorhynchus mykiss)

Kaveh AZIMZADEH 1 AMir AMNIATTALAB²

¹Young Researchers and Elite Club, Urmia Branch, Islamic Azad University, Urmia - IRAN ²Young Researchers and Elite Club, Urmia Branch, Islamic Azad University, Urmia - IRAN

Article Code: KVFD-2016-15812 Received: 04.04.2016 Accepted: 25.06.2016 Published Online: 27.06.2016

Citation of This Article

Azimzadeh K, Amniattalab A: Total sialic acid, oxidative stress and histopathological changes in rainbow trout saprolegniasis (Oncorhynchus mykiss). Kafkas Univ Vet Fak Derg, 23, 55-62, 2017. DOI: 10.9775/kvfd.2016.15812

Abstract

Saprolegniasis is known as one of the most important fungal diseases of salmonids along with high mortality and economic problems. One hundred and seven fish suffering from cutaneous *Saprolegnia* infections and the same number of healthy fish were selected and blood parameters along with histopathology assay were performed in all ones. The results indicated a significant increase ($P \le 0.01$) in total sialic acid, malondialdehyde, urea, creatinine, aspartate aminotransferase, total protein in plasma and a decrease in glucose, catalase, glutathione peroxidase and paraoxonase. Meanwhile, no significant alterations of alanine aminotransferase and superoxide dismutase were revealed in infected fish. Also, the histopathological findings observed in liver, especially glycogen storage and fatty inclusion and melanomacrophage centres in spleen. Tubular vascular degeneration along with cystic formation was identified in kidney. The results suggest that saprolegniasis develops substantial histopathological and blood profile changes in rainbow trout and recommend to pay more attention on some biochemical profiles such as MDA and TSA, due to cell health and defence against fungus on the skin respectively, along with hepatocyte function index (aspartate aminotransferase) and nitrogen metabolism (creatinine and urea) during disease management.

Keywords: Saprolegniasis, Blood parameters, Histopathology, Rainbow trout

Saprolegniyazis`li Gökkuşağı Alabalıklarında (Oncorhynchus mykiss), Toplam Siyalik Asit, Oksidatif Stres ve Histopatolojik Değişiklikler

Özet

Saprolegniya enfeksiyonu salmonid balıklarda yüksek mortalite ve ekonomik sorunlarla birlikte en önemli mantar hastalıklardan biri olarak bilinir. Yüz yedi adet Saprolegniya enfekte ve aynı sayıda sağlıklı balıklar seçilerek, histopatolojik analizler`ile birlikte bazı kan parametreleri incelendi. Plazma toplam siyalik asit, malondialdehit, üre, kreatinin, aspartat aminotransferaz ve toplam protein düzeylerinde artış (P<0.01) görülürken, glukoz miktarı miktarı`ile, katalaz, glutatiyon peroksidaz ve paraoksonaz aktivitesinde ise azalma (P<0.01) görüldü. Alanin aminotransferaz ve süperoksit dismutaz aktivitesinde anlamlı bir değişiklik görülmedi. Ayrıca, karaciğerde gözlenen histopatolojik bulgularda, glikojen depolanması ve yağ içerme ve dalakta melanomakrofaj merkezleri görüldü. Böbrek`de kistik oluşum`ile birlikte tubular vacuolar dejenerasyonu tespit edildi. Sonuçlar gökkuşağı alabalığında önemli histopatolojik ve kan profil değişikliklerini sebep olduğunu gösteriyor ki bu arada MDA ve TSA tertible hücre sağlığı ve deride oluşan mantara karşı savunmada özel önem taşıyorlar. Ayrıca hepatosit fonksiyon indeksi (aspartat aminotransferaz) ve azot metabolizması (kreatinin ve üre) gibi bazı biyokimyasal parametrelerin hastalık yönetiminde önemli rolları olabiliceği düşünüdü.

Anahtar sözcükler: Saprolegniasis, Kan parametreleri, Histopatoloji, Gökkuşağı alabalık

INTRODUCTION

Fungal diseases involve severe management problems in aquaculture farms and saprolegniasis is known as one of the main types salmonids diseases ^[1,2]. Saprolegniasis in addition to salmonid fish, has been also reported in crayfish

kn az@yahoo.com

(Astacus leptodactylus) ^[3]. Saprolegnia as major genus of water molds of Oomycete class possesses opportunistic, saprotrophic and necrotrophic traits. Naturally, it is found in fresh water ecosystems and environmental factors such as low whirlpool, low soluble oxygen, stress and over-crowding facilitate saprolegniasis occurrence in aquaculture

^{ACC} İletişim (Correspondence)

^{+98 914 3409583}

farms along with mortality in fresh water fish ^[4]. Acetylated derivative of neuraminic acid is sialic acid (SA) that is extensively dispensed in entirely vertebrate tissues, body fluids and in higher invertebrate ^[5,6]. It is worth mentioning that SA indwells the terminal location on macromolecules, cell membranes and it is known as an inflammatory marker ^[7-9]. Therefore, the determination of SA may be a valuable indicator for diagnosis and prognosis of inflammatory diseases. Also, evidences reveal the changes of serum SA in different diseases ^[5,10,11]. However, assay has not been observed about SA levels in fungal fish diseases such as saprolegniasis.

Free Radicals (FRs) such as superoxide anion, hydroxyl radical, as well as non-radical molecules like hydrogen peroxide are generated during normal metabolic processes into the cells and oxidative stress is acquired due to either excess production of FRs or shortage in antioxidant enzymes such as SOD, CAT, and GSH-Px [12-14]. Free radicals devastate polyunsaturated fatty acids of cell membrane lipids and causes lipid peroxidation which is used as determinant of oxidative stress and cellular injury indicator ^[15,16]. Malondialdehyde (MDA), one of the lipid peroxidation byproducts, is considered the most abundant and reliable biomarker either in assessment of lipid peroxidation or indirect detection of FRs levels [17-19]. MDA is merged with cell membrane and leads to intracellular damage, crosslinking with phospholipid and enzymes ^[20,21]. Consequently, overwhelming of antioxidant defence is believed to be the trigger of broad difference processes on various organs which are conducive to diseases and tissue damage ^[22,23]. Determination of antioxidant enzymes in fish diseases has been performed in various studies [23-25] and catalase (CAT), superoxide dismutase (SOD) and glutathione peroxidase (GSH-Px have been determined in most fish species [23,26]. Recently, one of the other antioxidant enzymes which has been paid more attention, is PON. It synthesized in liver and liberated into blood and belongs to esteric hydrolases that hydrolysis xenobiotics such as organophosphates. Furthermore, PON alleviate oxidative stress in tissues and cells and its activity has been reported in fish [27,28].

To our knowledge, this is first study to evaluate alterations of some blood parameters such as sialic acid (as inflammatory marker), oxidative stress indices and other parameters along with histopathology in *Oncorhynchus mykiss* saprolegniasis and likely some of them be effective in the management of saprolegniasis in Rainbow trout.

MATERIAL and METHODS

Examination of Saprolegniasis

This study was conducted in Urmia city during 2014-2015, Iran. Fish with lack of any internal and external parasites along with lack of bacterial infection which examined with clinical signs were selected for the study. Water quality consists of normal conditions such as water temperature 11°C heat low C, pH 7.2, oxygen concentration 6.8 mg/L. Three hundred and fifty-eight rainbow trout were assessed from eight aquaculture farms of Urmia and among them, one hundred and seven saprolegniasis rainbow trout without UDN (ulcerative dermal necrosis) disease symptoms were detected by white or gray patches on the head and fin with cotton-like appearance and were diagnosed by GYPS agar plates (Glucose-Yeast-Peptone agar) which is specific for *Saprolegnia* culture ^[29]. Also, the same number fish that were examined for lack of any saprolegniasis and other diseases (parasitic, viral and bacterial) signs were selected as the healthy group. This study was confirmed with the ethical approval (No: 0552762948126) in the Ethics Committee of Urmia Islamic Azad University.

Preparation of Blood Samples

Anesthesia was not performed on the fish because it can induce adverse effects on blood parameters ^[30]. Blood samples were collected from all fish via caudal vein into EDTA-contained tubes for hematologic tests and plasma preparation. Thereafter, all tubes were centrifuged with 4000 RPM for 10 min at room temperature.

Hematology and Plasma Chemistry

Standard micro-hematocrit method was carried out for packed cell volume (PCV) determination. Hemoglobin (Hb) measurement was determined according to cyanomethemoglobin method with spectrophotometer at 540 nm absorbance. White blood cells (WBC) and red blood cells (RBC) count were carried out with Dacie's solution as a diluting fluid [31]. Determination of mean corpuscular volume (MCV), mean corpuscular hemoglobin (MCH) and mean corpuscular hemoglobin concentration (MCHC) as the erythrocyte indexes were detected by Haney et al.^[32] method. Moreover, blood smears were stained with Giemsa solution 5% for differential count of leukocyte and blood parasites examination and specification of each cell percentage were counted in one hundred cells. TSA was determined by Sydow [33] method (spectrophotometric, Spekol-1500). SOD, CAT, GPx activities were assessed in erythrocyte hemolysis on the basis of manual methods, Abei [34] for CAT and commercial kits (Randox laboratories Ltd. G.B) for SOD, GSH-Px and total antioxidant capacity (TAC), (Auto analyzer, Alcyon-300, USA) as well as, GL, Urea, CREA, TPP, AST, ALT detected by commercial kits (Pars azmoon., Chemical co., Tehran, Iran) with Auto analyzer, Hitachi- 917, Japan. Finally, MDA levels and PON activity was detected by Satoh [35] and Furlong [36] method respectively (spectrophotometer, model Cecil, Italy).

Histopathological Examination

Tissue specimens of healthy and infected fish from liver, spleen and kidney were taken and rapidly fixed in neutral buffered formalin 10%. Thereafter, conventional paraffin wax embedding technique was performed in fixed specimens. Then, the sections were cut 5 microns in thickness and were stained by Hematoxyline and Eosin (H&E) and Periodic Acid Schiff (PAS) staining methods.

Statistical Analysis

Statistical analysis was accomplished in all analyses. Mean \pm SD and determination of variation between the data results were carried out with Student's *t*-test with SAS version 9.1 and significance level was specified at (P<0.01).

RESULTS

Saprolegniasis causes significant alterations in the majority of plasma biochemical profiles of infected fish compared to healthy ones (P≤0.01), which was documented in Table 1. Moreover, hematological values assessment was revealed in Table 2. According to the hematological results, HCT, Hb amount and RBC count decreased (P≤0.01). Neutrophilia, lymphopenia, monocytosis and eosinophilia occurred in saprolegniasis group than healthy ones. In respect of nitrogen metabolism, an increase in Urea and CREA and TPP was observed. In comparison with healthy ones, marked decrease of GL was exhibited in diseased fish. ALT and AST concentration as the liver function indices were different, there was significant elevation in AST with no remarkable alterations in ALT. High levels of TSA and MDA were determined in infected ones than healthy group and concentration of antioxidant enzymes considerably reduced. In the case of SOD, there are no significant alterations were detected.

Histopathologic results of this present study show that cutaneous saprolegniasis in Rainbow trout causes three

compared with control g		sikliklerini hasta grubun	
kontrol grubu ile karşılaştırıldığında ortaya çıkarır			
Parameters	Control Group	Patient Group	
TSA (mg/dl)	39.26±4.03	57.63±3.21 ⁺	
MDA (nmol/ml)	6.49±1.417	8.84±0.922 ⁺	
PON (U/L)	79.72±22.585	42.64±10.164 ⁺	
SOD (U/gHb)	1569.66±214.719	1789.31±769.025	
CAT (k/gHb)	102.70±13.547	61.85±8.102 ⁺	
GSH-Px (U/mgHb)	98.35±11.086	53.48±9.294 ⁺	
TAC (mmol/L)	0.86±0.7	0.47±0.11 ⁺	
GL (mg/dl)	78.24±5.861	56.92±5.943 ⁺	
CREA (mg/dl)	1.172±0.328	3.01±0.296 ⁺	
UREA (mg/dl)	6.32±1.573	12.6±2.236 ⁺	
TPP (g/dl)	5.03±0.367	5.85±0.506 ⁺	
AST (U/I)	179.64±55.3164	247.32±21.7595 ⁺	
ALT (U/I)	56.92±19.7081	68.56±18.6303	
ALT (U/I) Data are expressed as mo from the control group (F	\pm standard deviation		

Tablo 2. Aşağıdaki tablo, hematolojik değişiklikleri Saprolegniasis grubunda sağlıklı olanlarla karşılaştırıldığında gösterir		
Parameters	Control Group	Patient Group
PCV	42.68±3.14	30.8±2.34 ⁺
Hb	9.24±0.73	6.25±0.84 ⁺
RBC	3.09±0.46	1.26±0.15 ⁺
MCV	289.99±41.15	277.04±17.79
МСН	66.76±7.65	67.12±3.86
NEU	18.48±2.16	30.80±2.04 ⁺
LYM	69.68±1.84	55.44±5.23 [†]
MONO	2.60±1.41	6.36±1.91 ⁺
EOS	5.48±1.29	10.92± 4.15 ⁺
Data are expressed	, l as mean ± standard deviati	on: † Sianificantly different

Table 2. The following table denotes hematological alterations in

saprolegniasis group compared with healthy ones

from the control group (P<0.01)

lesions in different tissues. These are as follows: Liver: focal necrosis, edema, the increase of melanomacrophage centers, fatty change and glycogen storage state (*Fig. 1, Fig. 2*). Spleen: the increase of melanomacrophage centers (*Fig. 2*). Kidney: Tubular vacuolar degeneration, glomerular atrophy and partly increase of melanomacrophage centers (*Fig. 3*).

DISCUSSION

Sialic acid (SA) is known as a valuable marker for diagnosis and prognosis of inflammatory diseases. Motoi et al.^[37]. In this study, SA levels increased in infected group than non-infected ones. SA concentrations have been specified high during the course of many diseases. Citil et al.^[11]. We could not find any published studies about SA levels in rainbow trout saprolegniasis. In these circumstances, rise in TSA may be attributed to acute phase proteins elevation, because acute phase proteins, such as α1-acid glycoprotein, are sialated glycoproteins ^[37]. The another probable reason can be ascribed to interrelationship between SA and innate immune system of skin mucous. Fish skin mucous is involved as first line of defence against pathogens [38]. The multiple components of innate immune system are aggregated in fish skin mucous, such as glycoproteins, lysozyme, immunoglobulin, antimicrobial peptides, lectins, C-reactive proteins ^[39]. Besides, skin mucous secretions contain sialic acid in various fish species and sialated glycoproteins constitute in skin mucous ingredients ^[40]. They involve in restrain and protection against bacterial break down and viral invasion [41]. Since SA is firmly bounded to bacterial macromolecules and bacteria, thereby impede the adherence of pathogen agents to epithelial cells [42]. It is likely that sialic acid of skin mucous interacts with saprolegnia spp for hindering its extension. Therefore, SA increases in blood for compensation of SA consumption in skin mucous.

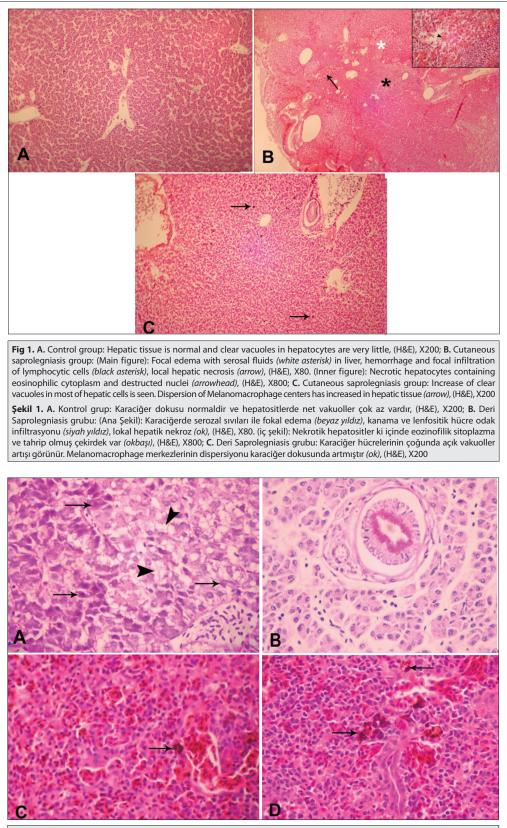

Fig 2. A. Cutaneous saprolegniasis group: Focal fatty change (arrowhead) and cytoplasmic aggregations of glycogen in hepatocytes (arrow), (PAS), X960; B. Control group: Normal appearance of hepatic tissue, (PAS), X960; C. Control group: Normal splenic tissue containing few melanomacrophege centers (arrow), (H&E), X960; D. Cutaneous saprolegniasis group: Hyper activation and increase of melanomacrophage centers (arrow) in spleen, (H&E), X960

Şekil 2. A. Deri Saprolegniasis grubu: Fokal yağlı değişim ve hepatositlerin sitoplazmasında glikojen toplamaları *(ok),* (PAS), X960; B. Kontrol grubu: Karaciğer dokusunun normal görünümü, (PAS), X960; C. Kontrol grubu: Normal dalak dokusu içeren birkaç melanomakrofaj merkezleri *(ok),* (H&E), X960; D. Deri Saprolegniasis grubu: Hiperaktivasyon ve dalakta melanomacrophage merkezlerinin artışı *(ok),* (H&E), X960

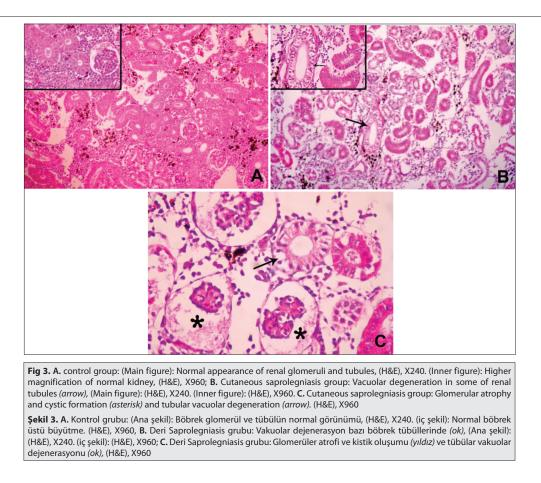

Enhancement of Urea and Crea in oncorhynchus mykiss have been revealed in viral haemorrhagic septicemia (VHS) [43] and after seven-day post-infection of Tilapia nilotica with saprolegnia parasitica [4] which may be attributed to kidney insufficiency due to the infestation of Saprolegnia hyphae. Versus, Rehulka [43] reported Crea decrease in Atlantic salmon vibriosis. In the present study, high nitrogen metabolism values (Urea and Crea) in infected ones can be attributed to saprolegniasis induced-kidney insufficiency. Infected fish exhibited an increase in TPP concentration compared to healthy ones. TPP is considered as health index in fish medicine and some factors induce hyperproteinemia, such as metabolism severity, nutrition, health status and high stocking density [44,45]. This might have been the case in our study as high TPP is attributed to fluid volume disorders, overcrowded stockings and/or elevation of acute phase proteins due to saprolegniasis. In the present study, AST increase was accompanied by no significant alterations of ALT, which may suggest effects of fungus toxins or presence of Saprolegnia spp hyphae in liver. Also, histopathological results confirm liver damage. High activity of ALT was exhibited in Atlantic Salmon Vibriosis, Rehulka^[43] but Zaki et al.^[4] reported AST increase in Tilapia nilotica affected Saprolegnia parasitica. Moreover, bacterial infection of Rainbow trout such as Aeromonas salmonocida contributes in significant elevation of transaminases [43]. Plasma MDA as an indicator of lipid peroxidation and oxidative stress index, Elia et al.[24] also significantly increased in present study. We did not find any study about plasma MDA changes in fish fungal diseases. It suggests the production of free radicals and lipid peroxidation. Arabi and Alaeddini ^[26] and Vutukuru et al.^[20] revealed MDA increase in Oncorhynchus mykiss gill hemogenate and visceral tissue of Esumus danricus, respectively. However, some studies have reported low levels of MDA in rainbow trout and Teleost [25,46] which is not in accordance with our study. In recent study, antioxidant enzymes (CAT, GSH-Px and TAC) were determined to be low. It postulated that their impression on oxidative stress lead to alleviation and/or is ascribed to low nutrition conditions. Mathew et al.^[47] indicated significant reduction of CAT, GSH-Px and TAC in infected Penaeus monodon with white spot syndrome virus (WSSV) and Castex et al.^[18] reported decrease of CAT and GSH-Px activities in affected Litopenaeus stylirostris with Vibrio nigripulchritudo infection. There was no significant change in SOD activity which agrees with unchanged liver SOD activity in affected rainbow trout with copper rich foods. Knox et al.^[48]. However, SOD alterations have been investigated in some studies ^[25,49]. The GL concentration as the main analyte of carbohydrate metabolism accompanied with significant decrease. This may have been the case in our study as saprolegniasis causes anorexia and/or induction of glycogenesis (glycogen accumulation) in liver, which is confirmed with histopathological findings (PAS staining). We could not find any information regarding possible link

between plasma GL with glycogen storage in rainbow trout saprolegniasis. Pescador et al.^[50] revealed relevance of hypoxia with glycogen accumulation and indicated that hypoxia-inducible factor causes glycogen synthase promotion in human muscle as well as hypoxia induce steatohepatitis in mice [51]. Since, based on Brauner and Wang study [52], hypoxia arises during anaemia. Therefore, it is possible that anaemia-induced hypoxia leads to glycogen accumulation along with fatty changes (steatohepatitis) in liver of saprolegniasis group. Furthermore, bacterial infections and VHS diminish GL concentration in rainbow trout while some of diseases such as overcrowding stress, heavy metals, herbicides and pesticides cause GL enhancement [43,45,53,54]. PON plays a vital role in Xenobiotic biotransformation and protects against lipid peroxidation [55,56]. Many studies reported PON activity in human [57], but, no comprehensive studies have been done regarding PON in veterinary medicine. In this study, PON concentration was found to be low. Most probably PON involves as inhibitory role on lipid peroxidation reaction. In this study, saprolegniasis caused marked alterations in hematology parameters than healthy ones including low values of PCV, RBCs count and Hb without significant changes in MCV, MCH, which indicated anaemia. Low count of peripheral RBC may associate with lose of hemapoietic tissue. Erslev [58] reported concurrent incidence of chronic renal failure along with uremia which is regularly accompanied by anaemia and its intensity is correlated with uremia severity. It is worth noting that many published studies have reported induction of anaemia in salmonids with bacterial and fungal infection [43,59]. It is postulated that kidney insufficiencymediated uremia is caused anaemia in saprolegniasis group. Zaki [4] also pointed out correlation between plasma cortisol level with PCV, Hb and RBC reduction in Tilapia nilotica. It is more likely that occurrence of high cortisol level through disease induced- stress plays another cause in decrease of PCV, Hb and RBC with above mentioned mechanism in saprolegniasis. The significant increase of WBCs such as neutrophil, eosinophil and monocyte with lymphocyte decrease were noticed in the present study, which denotes cellular-immunity system interaction with fungal infection, Jamalzadeh [59]. Also, lymphopenia is attributed to three different mechanisms. Firstly, stress induced lymphopenia with following mechanisms, lymphocyte re-dispensation to lymphoid organs, cell destruction or decrease in blood circulation due to high levels of cortisol. Secondly, hypoxia-induced lymphopenia and thirdly, lymphocyte infiltration to tissues which it has been documented in Fig. 1-B^[60-62].

Histopathological process carried out in liver, kidney and spleen. The results suggest that saprolegniasis-induced hypoxia may involve in glycogen accumulation and fatty changes into hepatocyts, second, the observed liver and renal damage could attribute to invasion of *saprolegnia* spp hyphae. In spleen, the increase of melanomacrophage centers usually occurs through antigens confrontation. According to the comparison of histopathologic results of control group with saprolgniasis ones, it indicated that the increase of melanomacrophage centers in spleen may ascribe to contamination by *Saprolegnia* spp.

In conclusion, these results showed the saprolegniasis impresses on blood parameters of rainbow trout with histopathological changes in different organs. These findings may persuade attempts to expand the importance of biochemistry and clinical hematology in the health screening programs of the rainbow trout in intensive aquaculture.

REFERENCES

1. Hossein MMA, Hatai K: *Saprolegnia salmonis* sp. nov isolated from sockeye salmon, *Onchrhynchus nerka*. *Mycoscience*, 40, 387-391, 1999. DOI: 10.1007/BF02464392

2. Espeland S: Prevention of *Saprolegnia* on Rainbow Trout Eggs. *BSc Thesis*, University of the Faroe Islands, 2004.

3. Avsever ML, Polat SH, Turk N, Metin DY: Saprolegnia sp. and Aeromonas hydrophila Isolation from Freshwater-Crayfish (Astacus leptodactylus). Kafkas Univ Vet Fak Derg, 17, 873-875, 2011. DOI: 10.9775/kvfd.2011.4714

4. Zaki SM, Fawzi OM, Jackey EJ: Pathological and biochemical studies in tilapia nilotica infected with *Saprolegnia parasitica* and treated with potassium permanganate. *Am Eurasian J Agric & Environ Sci*, 3, 677-680, 2008. DOI: 10.1016/j.ijvsm.2013.04.001

5. Guzel M, Askar TK, Kaya G, Atakisi E, Erbil Avci G: Serum sialic acids, total antioxidant capacity, and adenosine deaminase activity in cattle with theileriosis and anaplasmosis. *Bull Vet Ins Pulawy*, 52, 227-230, 2008.

6. Lacomba R, Salcedo J, Alegia AM, Lagarda J, Barber R, Matencio E: Determination of sialic acid and gangliosides in biological samples and dairy products: A review. *J Pharm Biomed Analysis*, 51, 346-357, 2010. *DOI*: 10.1016/j.jpba.2009.04.023

7. Haq M, Haq S, Tutt P, Crook M: Serum total sialic acid and lipidassociated sialic acid in normal individuals and patients with myocardial infarction and their relationship to acute phase proteins. *Annals Clin Biochem*, 30, 383-386, 1993. DOI: 10.1177/000456329303000406

8. Thougaard AV, Hellmen E, Jensen AL: Total serum sialic acid is a general disease marker rather than a specific tumour marker in dogs. *J Vet Med Series A*, 45, 471-479, 1998. DOI: 10.1111/j.1439-0442.1998.tb00850.x

9. Nazifi S, Haghkhah M, Asadi Z, Ansari-Lari M, Tabandeh M, Esmailnezhad Z, Aghamir M: Evaluation of sialic acid and acute phase proteins (haptoglobin and serum amyloid a) in clinical and subclinical bovine mastitis. *Pakistan Vet J*, 31, 55-59, 2011.

10. Chrostek L, Cylwik B, Panasiuk A, Adamusiak DB, Gruszewska E: Lipid-bound sialic acid (LSA) in liver diseases of different etiologies. *Annals Hepatol*, 10, 150-154, 2011.

11. Citil M, Gunes V, Karapehlivan M, Atalan G, Marasli S: Evaluation of serum sialic acid as an inflammation marker in cattle with traumatic reticulo peritonitis. *Revue Méd Vét*, 155, 389-392, 2004.

12. Abdelmajeed NA: Oxidative tissue damage induced by citalopram in rat different organs. *Res J Med and Med Sci*, 4, 580-586, 2009

13. Atmaca M, Tezcan E, Kuloglu M, Ustundag B, Tunckol H: Antioxidant enzyme and malondialdehyde values in social phobia before and after citalopram treatment. *European Arch Psych Clin,* 254, 231-235, 2004. DOI: 10.1007/s00406-004-0484-3

14. Dimri U, Sharma MC, Yamdagni A, Ranjan R, Zama MMS: Psoroptic mange infestation increases oxidative stress and decreases antioxidant status in sheep. *Vet Parasitol,* 168, 318-322, 2010. DOI: 10.1016/j.vetpar. 2009.11.013

15. Magni F, Panduri G, Paolocci N: Hyprothermia triggers iron-

dependent lipoperoxidative damage in the isolated rat heart. *Free Radical Biol Med*, 16, 465-476, 1994. DOI: 10.1016/0891-5849(94)90124-4

16. Halliwell B, Chirico S: Lipid peroxidation: Its mechanism, measurement, and significance. *Am J Clin Nut*, 57, 715-725, 1993.

17. Crnogaj M, Petlevski R, Mrljak V, Kis I, Torti M, Kucer N, Matijatko V, Sacer I, Stokovic I: Malondialdehyde levels in serum of dogs infected with *Babesia canis. Vet Med*, 55, 163-171, 2010.

18. Castex M, Lemaire P, Wabete N, Chim L: Effect of probiotic *Pediococcus acidilactici* on antioxidant defences and oxidative stress of *Litopenaeus stylirostris* under *Vibrio nigripulchritudo* challenge. *Fish Shellfish Immunol*, 4, 622-631, 2010. DOI: 10.1016/j.fsi.2009.12.024

19. Deger S, Deger Y, Bicek K, Ozdal N, Gul A: Status of lipid peroxidation, antioxidants, and oxidation products of nitric oxide in equine babesiosis: Status of antioxidant and oxidant in equine babesiosis. *J Equine Vet Sci*, 29, 743-747, 2009. DOI: 10.1016/j.jevs.2009.07.014

20. Vutukuru SS, Chintada S, Madhavi KR, Rao JV, Anjaneyulu Y: Acute effects of copper on superoxide dismutase, catalase and lipid peroxidation in the freshwater teleost fish, *somus danricus. Fish Physiol Biochem*, 32, 221-229, 2006. DOI: 10.1007/s10695-006-9004-x

21. Rice-Evans C, Baurdon R: Free radical-lipid interactions and their pathological consequences. *Prog in Lipid Res*, 32, 71-110, 1993. DOI: 10.1016/0163-7827(93)90006-I

22. Fontagné S1, Lataillade E, Brèque J, Kaushik S: Lipid peroxidative stress and antioxidant defense status during ontogeny of rainbow trout (*Oncorhynchus mykiss*). *British J Nut*, 100, 102-111, 2008. DOI: 10.1017/ S0007114507876215

23. Trenzado C, Hidalgo MC, García-Gallego M, Morales AE, Furné M, Domezain A, Domezain J, Sanz A: Antioxidant enzymes and lipid peroxidation in sturgeon *Acipenser naccarii* and trout *Oncorhynchus mykiss*. A comparative study. *Aquaculture*, 254, 758-767, 2006. DOI: 10.1016/j. aquaculture.2005.11.020

24. Elia AC, Galarini R, Taticchi M.I, Dorr AJ, Mantilacci L: Antioxidant responses and bioaccumulation in *Icttalurus melas* under mercury exposure. *Ecotoxicol and Environ Safety*, 55, 162-167, 2003. DOI: 10.1016/S0147-6513(02)00123-9

25. Ates B, Orun I, Talas ZS: Effects of sodium selenite on some biochemical and hematological parameters of rainbow trout (*Oncorhynchus mykiss* Walbaum, 1792) exposed to Pb²⁺ and Cu²⁺. *Fish Physiol and Biochem*, 34, 53-59, 2007. DOI: 10.1007/s10695-007-9146-5

26. Arabi M, Alaeddini MA: Metal-ion-mediated oxidative stress in the gill homogenate of rainbowtrout (*Oncorhynchus mykiss*) antioxidant potential of manganese, selenium and albumin. *Biol Trace Element Res,* 108, 155-168, 2005. DOI: 10.1385/BTER:108:1-3:155

27. Karatas T, Kocaman EM: Comparison of Paraoxonase activity, malondialdehyde and high-density lipoprotein levels in cultuvated normal and albino rainbow trout reared in the same conditions. *Kafkas Univ Vet Fak Derg*, 18, 87-90, 2012. DOI: 10.9775/kvfd.2011.4971

28. Bastos C, Folly E, Rossini A, Ceccarelli PS, Senhorini JA, Bastos JC: Paraoxonase activity in liver of Paco, *Piaractus mesopotamicus holmberg* (Characidae). *Rev Bras Zool*, 15, 677-685, 1998. DOI: 10.1590/S0101-81751998000300012

29. Willoughby LG, Pickering AD: Viable *saprolegniaceae* spores on the epidermis of the salmonid fish *Salmo trutta* and *Salvelinus alpinus. Trans Br Mycol So*, 68, 91-95, 1977. DOI: 10.1016/S0007-1536(77)80157-5

30. McKnight IMA: Hematological study on the mountain whitefish *Popium willasemi. J Fisheries Res Board Canada*, 23, 45-64, 1996.

31. Blaxhall PC, Daisley KW: Routine haematological methods for use fish with blood. *J Fish Biol*, 5, 771-781, 1973. DOI: 10.1111/j.1095-8649.1973.tb04510.x

32. Haney DC, Hursh DA, Mix MC, Winton JR: Physiological and hematological changes in chum salmon artificially infected with erythrocytic necrosis virus. *J Aquatic Anim Health*, 4, 48-57, 1992. DOI: 10.1577/1548-8667(1992)004<0048:PAHCIC>2.3.CO;2

33. Sydow G: A simplifield quick method for determination of sialic acid in serum. *Biomed Biochim Acta*, 44, 1721-1723, 1985.

34. Aebi H: Catalase *in vitro. Methods Enzymol*, 105, 121-126, 1984. DOI: 10.1016/S0076-6879(84)05016-3

35. Satoh K: Serum lipid peroxide in cerebrovascular disorders determined by new colorimetric method. *Clinica Chimica Acta*, 90, 37-43, 1978. DOI: 10.1016/0009-8981(78)90081-5

36. Furlong CE, Richter RJ, Seidel SL, Motulsky AG: Role of genetic polymorphism of human plasma paraoxonase/arylesterase in hydrolysis of the metabolites chlorpyrifos oxon and paraoxon. *Am J Human Genetics*, 43, 230-238, 1988.

37. Motoi Y, Kimura Y, Wakamatsu H, Shimbayashi K: Determination and clinical evaluation of sialic acid and mucoprotein in bovine blood. *National Ins Anim Health*, 37, 643-649, 1984. DOI: 10.12935/jvma1951.37.643

38. Ellis AE: Innate host defence mechanisms of fish against viruses and bacteria. *Devel Comp Immunol*, 25, 827-839, 2001. DOI: 10.1016/S0145-305X(01)00038-6

39. Shephard KL: Functions for fish mucus. *Rev Fish Biol and Fisheries*, 4, 401-429, 1994. DOI: 10.1007/BF00042888

40. Sumi T, Hama Y, Maruyama D, Asakawa M, Nakagawa H: Isolation and properties of a sialoglycoprotein from the skin mucus of the stingray *Dasyatis akajei. Fish Sci*, 63, 453-458, 1997. DOI: 10.2331/fishsci.63.453

41. Nigam AK, Kumari U, Mittal S, Mittal AK: Comparative analysis of innate immune parameters of the skin mucous secretions from certain freshwater teleosts, inhabiting different ecological niches. *Fish Physiol and Biochem*, 38, 1245-1256, 2012. DOI: 10.1007/s10695-012-9613-5

42. Traving C, Schauer R: Structure, function and metabolism of sialic acids. *Cellular and Mol Life Sci*, 54, 1330-1349, 1998. DOI: 10.1007/ s000180050258

43. Rehulka J: Haematological analyses in rainbow trout Oncorhynchus mykiss affected by viral haemorrhagic septicaemia (VHS). *Dis Aquat Organ*, 56, 185-193, 2003. DOI: 10.3354/dao056185

44. Svoboda M, Kouril J, Hamackova J, Kalab P, Savina L, Svobodova Z, Vykusova B: Biochemical profile of blood plasma of Tench (*Tinca tinca L.*) during pre- and post spawing period. *Acta Vet Brno*, 70, 259-268, 2001. DOI: 10.2754/avb200170030259

45. Joseph JP: Alteration of certain blood parameters of freshwater teleost *Mystus vittatus* after chronic exposure to Metasystox and Sevin. *Fish Physiol and Biochem*, 33, 15-20, 2006. DOI: 10.1007/s10695-006-9112-7

46. Varghese S, Oommen OV: Long-term feeding of dietary oils alters lipid metabolism, lipid peroxidation, and antioxidant enzyme activities in a Teleost (*Anabas testudineus* Bloch). *Lipids*, 35, 757-762, 2000. DOI: 10.1007/s11745-000-0582-2

47. Mathew S, Kumar KA, Anandan R, Viswanathan Nair PG, Devadasan K: Changes in tissue defense system in white spot syndrome virus (WSSV) infected *Penaeus monodon*, comparative biochemistry and physiology - Part C. *Toxicol & Pharmacol*, 145, 315-320, 2007. DOI: 10.1016/j.cbpc. 2007.01.001

48. Knox D, Cowey CB, Adron JW: Effects of dietary zinc intake upon copper metabolism in rainbow trout (*Salmo gairdneri*). Aquaculture, 40, 199-207, 1984. DOI: 10.1016/0044-8486(84)90187-X

49. Zikic RV, Stajn AS, Pavlovic SZ, Ognjanovic BI, Saicic ZS: Activities of superoxide dismutase and catalase in erythrocytes and plasma transaminases of goldfish (*Carassius auratus gibelio* Bloch) exposed to cadmium. *Physiol Res*, 50, 105-111, 2001.

50. Pescador N, Villar D, Cifuentes D, Garcia-Rocha M, Ortiz-Barahona A,Vazquez S, Ordonez A, Cuevas Y, Morales DS, Garcia- Bermejo ML, Landazuri MO, Guinovart J, Del Peso L: Hypoxia promotes glycogen accumulation through hypoxia inducible factor (hif)-mediated induction of glycogen synthase, *PLoS ONE*, 5(3): e9644, 2010. DOI: 10.1371/journal. pone.0009644

51. Piguet AC, Stroka D, Zimmermann A, Dufour JF: Hypoxia aggravates non-alcoholic steatohepatitis in mice lacking hepatocellular PTEN. *Clin Sci*, 118, 401-410, 2010. DOI: 10.1042/CS20090313

52. Brauner C.J, Wang T: The optimal oxygen equilibrium curve: A comparison between environmental hypoxia and anemia. *Am Zool*, 37, 101-108, 1997. DOI: 10.1093/icb/37.1.101

53. Montero D, Izquierdo MS, Tort L, Robaina L, Vergara JM: High stocking density produces crowding stress altering some physiological and biochemical parameters in gilthead seabream, *Sparus aurata*, juveniles. *Fish Physiol and Biochem*, 20, 53-60, 1999. DOI: 10.1023/A: 1007719928905

54. Velisek J, Svobodova Z, Piackova V, Sudova E: Effects of acute exposure to metribuzin on some hematological, biochemical and histopathological parameters of common Carp (*Cyprinus carpio L.*). *Bull Environ Cont and Toxicol*, 82, 492-495, 2009. DOI: 10.1007/s00128-009-9648-1

55. James RW: A long and winding road: defining the biological role and clinical importance of paraoxonases. *Clin Chem and Lab Med*, 44, 1052-1059, 2006. DOI: 10.1515/CCLM.2006.207

56. Aviram M, Rosenblat M: Paraoxonase and cardiovascular diseases: Pharmacological and nutritional influences. *Curr Op Lipidol*, 16, 393-399, 2005.

57. Turk R, Juretic D, Geres D, Turk N, Rekic B, Simeon-Rudolf V, Svetina A: Serum paraoxonase activity and lipid parameters in the early postpartum

period of dairy cows. Res Vet Sci, 76, 57-61, 2004. DOI: 10.1016/j.rvsc. 2003.08.001

58. Erslev AJ, Besarab A: Erythropoietin in the pathogenesis and treatment of the anemia of chronic renal failure. *Kidney Int*, 51, 622-630, 1997. DOI: 10.1038/ki.1997.91

59. Jamalzadeh HR, Keyvan A, Ghomi MR, Gerardi F: Comparison of blood indices in healthy and fungal infected Caspian salmon (*Salmo trutta caspius*). *Afr J Biotechnol*, 8, 319-322, 2009.

60. Choi K: Modulation of immune function parameters in fish caused by sudden environmental changes dissertation. University of North Carolina, 2004.

61. Dolin R, Reichman RC, Fauci AS: Lymphocyte populations in acute viral gastroenteritis. *Infect Immun*, 14, 422-428, 1976.

62. Ishikawa NM, Ranzni-Paiva MJT, Lombardi JV, Ferreira CM: Hematological parameters in Nile *Tilápia, Oreochromis niloticus* Exposed to sub-lethal concentrations of mercury. *Braz Arch Biol Tech*, *4*, 619-626, 2007. DOI: 10.1590/S1516-89132007000400007